

PIJAR

Paryeshana International Journal of Ayuredic Reserach

www.pijar.org
ISSN:2456:4354

MANAGEMENT OF FISTULA-IN-ANO (BHAGANDARA) WITH SHARASUTRA -A CASE STUDY

Dr.Ganapthirao.I¹, Dr.Chandrakanth Halli²

¹Ph.D.Scholar, ²Professor & H.O.D, Depatrment of Post Graduete Studies in Shalya Tantra, N.K.Jabshetty Ayurvedic Medical Collage & P.G.Centre,Bidar-585403(Karnataka)

DOI: https://doi.org/10.47071/pijar.2021.v06i06.06

ABSTRACT

Fistula in Ano is a chronic inflammatory condition having a tubular structure with opening in the Anorectal canal at one end and surface of perineum or perianal skin on the other end. Any opening in perianal area with chronic pus discharge indicates fistulous tract. Prolong sitting, unhygienic condition, obesity, repeated irritation due to hair may increase the risk of occurrence. In Ayurveda it is correlated with Bhagandara and Acharya Sushruta mentioned five types of Bhagandara. He had explained Shastra karma along with Kshara karma and Bheshaja chikitsa for treatment. Here a case of fistula in Ano in a 30-year male patient was examined in Shalya OPD and treated with Ksharasutra, considering it as an ideal procedure in treatment of Bhagandara as it cuts and curettes the unhealthy tissue present inside the fistulous tract.

KEYWORDS: Bhagandara, kshara sutra, fistula in ano.

INTRODUCTION:

In Ayurveda it is mentioned that certain clinical condition requires surgical intervention for better cure. Charaka mainly a Kayachikitsa treatise also stated that the diseases like Gulma, Arsha, Bhagandara, Ashmari may require surgical intervention. Sushruta has discussed in the detail about

various Shastra karma along with Anushastra karma which includes Agnikarma, Jalaukavcharana and Ksharakarma. Kshara is considered as one of the most important parasurgical procedure as it can produce excision, incision, scrapping and can pacify all three Doshas.

Kshara application in the form of

Ksharasutra, in anorectal diseases has become more popular due to its easy approach and low rate of recurrence. Ksharasutra induces both mechanical and chemical cutting and healing. Direct reference of Ksharasutra is found in Sushruta for treatment of Nadivrana. Chakradatta referred has to a medicated thread coated with Snuhi and Haridra powder in treatment of Arsha and Bhagandara. But modified ksharasutra available now a day is re- established by the Dept. of Shalya Tantra Banaras Hindu University. The standard Ksharasutra is prepared by 11 coatings of Snuhi Ksheera then 7 coatings of Snuhi Ksheera and Apamarga Kshara and then again 3 coatings of Snuhi Ksheera and Haridra Churna.

In this case used Ksharasutra is prepared by 11 coatings of Arka Ksheera then 7 coatings of Arka Ksheera and Palasha Kshara and then again 3 coatings of Arka Ksheera and Haridra Churna. This Kshara Sutra is used in treatment of fistula in ano due to its cutting, curetting and healing effect as well as it controls the infection. In this study a case report of Fistula in

Ano treated by Ksharasutra which was cured and no further complaints were found in the patient during follow up period.

Ayurvedic view of bhagandar and kshara sutra Acharya Sushruta described Fistula in Ano under the heading Bhagandar along with its symptoms, types and its management. The disease which creates Darana (tear) like yoni in the area of pelvis, rectum & urinary bladder is called as Bhagandar and when these are not opened it's called as Bhagandar Pidaka. An abnormal passage between a hollow or tubular organ (bhaga, guda, or basti) and the body surface or between two hollow or tubular organs is called fistula.

Kshara destroys the vitiated tissue and make them fall off. It is the most important among Shastra and Anushastra because it does functions like excision, cutting and scrapping, also mitigates all the three doshas. Sushruta described Acharya nadivrana (sinus) should be cut open by Kshara Sutra and also, he said the same procedure should be adopted for Bhagandara.

Case 1- Palashaksharasutra in situ before & during treatment of Bhagandara

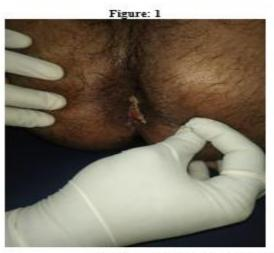

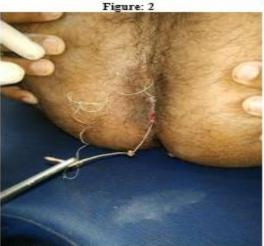

After cut through of Bhagandara by Palashaksharasutra Figure: 3 Figure: 4

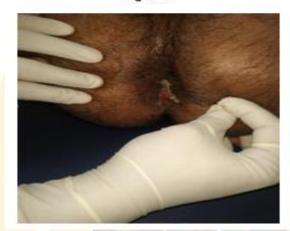

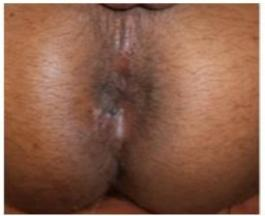

CASE REPORT

Patient Name- xxxx, Age- 37-year, Gender- male Occupation- Police man Date of admission- 14/6/2021 Date of recovery-18/7/2018

Chief complaints and duration

Patient complains of pus discharge with mild pain at the right side of perianal region in the last 6 months.

H/o present illness

Patient was apparently normal before 6 months. Then he had developed boil with intermittent discharge in perianal region since last 6 months. He also

complained of mild pain and discomfort while sitting and continuous pus discharge in the last 1-2 months. He had taken analgesics for it, but didn't get any relief.

Therefore, for further treatment he came to OPD of Shalyatanra, Sri Siddarameshwara Ayurvedic Medical College & Hospital, Bidar.

Family history

No H/O HTN, DM or any other major illness

General examination G.C-moderate Afebrile

CVS- S1 S2 Normal.

Pulse- 82/min, BP- 110/70 mm Hg, RS-Chest clears on both sides.

Digestive System- Appetite- normal, Bowel- constipated. Uro-genital System- NAD

Local examination

In lithotomy position of patient, the findings observed were: patient had hairy perineal region with a small opening in right side of perianal region with seropurulant pus discharge through that opening, tenderness on touch with indurations was felt around external opening. Probing was done from external opening to access the internal opening but internally it was fibrosed. About 5 cm tract was found during probing.

On proctoscopic examination no any anal pathology was seen. After complete examination the diagnosis was confirmed as Fisula in Ano i.e. Bhagandar.

In this patient perianal skin was normal with no dermatitis.

Ksharsutra application Pre-operative prepration

Local part preparation i.e., shaving was not done as patient didn't allow due to some ritual believe. 5gm panchasakar churna with luke warm water was given to the patient at night before operation. Proctoglycerin enema was given at early morning on day of operation. After proper bowel passed, patient was taken to recovery room and injection T.T. 0.5ml IM was given and plain xylocaine 2% was given subcutaneously for sensitivity test.

Oprerative procedure

Patient was taken in lithotomy position on operation theatre table.

After proper painting and drapping, local anaesthesia with 2% xylocaine was infiltrated nearby opening and around anal verge.

Reassessment of extension of tract was done by probing. Probe was removed through anal opening via internal opening after feeding of ksharasutra and ksharasutra ligated appropriately. Complete hemostasis was maintained and T bandaging was done.

Postoperative procedure

Ayurvedic medicines and sitz bath was given. Patient was admitted to the Hospital for 7 days till next ksharasutra was changed.

Oral medications

Triphala guggulu tid
Gandhak rasayan tid
Panchasakar churna 3grams
Sitz bath with triphala kwath.

Patient was advised to take khichdi and daliya during hospital stay. He was also advised to resume his normal day to day activities.

Follow up

Patient was discharged from hospital after 1st ksharasutra change and then asked for changing ksharsutra every 7th day till cutting of the tract. Warm water sitz bath and jatyadi taila local application was done during this period. Patient was allowed to do his routine job after discharged from hospital. After 6 sitting the tract was totally cut and healing was achieved simultaneously. Jatyadi taila application on scar mark was advised.

DISCUSSION

Sushruta described the treatment of fistula in ano as bheshaj, ksarakarma, agnikarma and Shastra karma. In modern medicine treatment like fistulotomy, fistulectomy, seton ligation are indicated. These treatments have more recurrence rate and postcomplications like operative haemorrhage, pain, delayed healing etc. In comparison to Modern Treatment Ksharasutra ligation is better due to its minimal complications and less recurrence. Even fecal incontinence and anal stricture are not seen in this

case.

The application of Ksharasutra is having anti- inflammatory and anti-microbial property and due to its alkaline property helps in cutting and healing. Cutting mainly occurs due to local action of kshara, snuhi and the mechanical pressure of ksharasutra knot. Haridra powder having antiseptic action helps in healing of the tract.

CONCLUSION

The incidence of fistula in ano is increasing now a day due to improper job style where a person sits for long hard surfaces. time on The management of anorectal diseases need a complete knowledge anorectal anatomy and pathophysiology. Also, it needs to be diagnosed early so that appropriate treatment can be given without delay. Ksharasutra helps in removal debridement and also prevent from bacterial infections. Ksharasutra at a time provides both cutting and healing so we can use it in any type of fistula tract. So, we conclude that in fistula in ano ksharasutra treatment is a better option due minimum complication and patient can resume normal activities earlier.

REFERENCES

- Vaidya Yadavji Trikamji Acharya,
 Sushruta Samhita, Nidan Sthan,
 Chaukhamba Publications.
- Vaidya Yadavji Trikamji Acharya,
 Sushruta Samhita, Chikitsa Sthan,
 Chaukhamba Publications.
- 3. Kaviraj Ambika Dutta Shastri, Sushruta

- Samhita, Nidan Sthan, Chaukhamba Sanskrit Samsthan.
- 4. Kaviraj Ambika Dutta Shastri, Susruta Samhita, Chikitsa Sthan, Chaukhamba Sanskrit Samsthan.
- Treatment of Fistula in Ano with Kshara Sutra Treatment.

Corresponding author:

Dr.Ganapthirao.I, Ph.D.Scholar

Depatrment of Post Graduete Studies in Shalya Tantra, N.K.Jabshetty Ayurvedic Medical Collage & P.G.Centre, Bidar-585403(Karnataka)

Email: i.ganpathi@gmail.com

Published BY:

Shri Prasanna Vitthala Education and Charitable Trust (Reg)

Source of Support: NIL

Conflict of Interest: None declared

RYESHANA